

Image of the Month

Evangelos P. Misiakos, MD; Theodore Liakakos, MD; Urania Preza, MD;
Constantinos Fotiadis, MD; Anastasios Macheras, MD

A 72-YEAR-OLD PATIENT PRESENTED WITH A bulging right scrotal hernia that caused worsening discomfort. The patient was a smoker and had hypertension that was being treated by medication. The hernia was repaired laparoscopically using the transabdominal preperitoneal polypropylene (TAPP) approach. At surgery the large sac of a direct hernia (with a small bowel loop within it) and the smaller sac of an indirect hernia were found. The hernia sac and its contents were reduced, and a piece of polypropylene mesh measuring 12 cm × 13 cm was placed preperitoneally and stabilized with tacks to the pubic symphysis and the pectineal ligament; thereafter, it was covered with a peritoneal patch.

Author Affiliations: Third Department of Surgery, University of Athens School of Medicine, Attikon University Hospital, Athens, Greece.

Two months later the patient presented with a firm round mass, which was slightly tender upon palpation, in the area of the right internal inguinal ring. The patient was referred for ultrasonographic imaging, which revealed a nonhomogeneous round mass (4-5 cm in diameter), but surgeons could not identify any connection between this mass and the internal inguinal ring. The mass was excised using local anesthesia. An encapsulated multilocular cyst 5 cm in diameter, located next to the internal lacuna of the spermatic cord, was found (**Figure 1**). The cyst was opened, and a yellowish pulp was revealed in the interior (**Figure 2**). The cyst and pulp were sent for histological examination.

What Is the Diagnosis?

- A. Nonreducible recurrent hernia
- B. Enlarged lymph nodes
- C. Seroma
- D. Chronic abscess

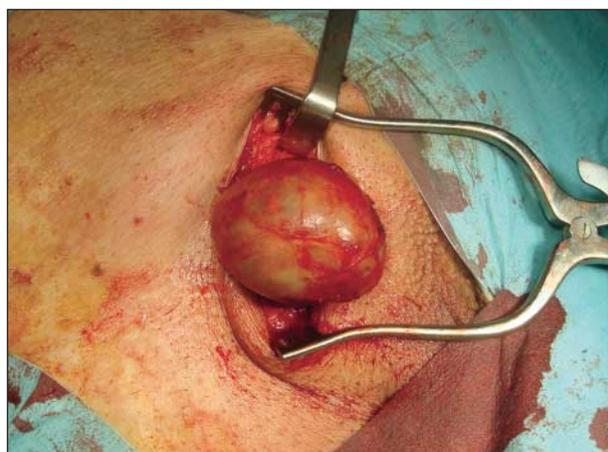

Figure 1. View of the intraoperative site. A 5-cm encapsulated cyst is seen adjacent to the spermatic cord.



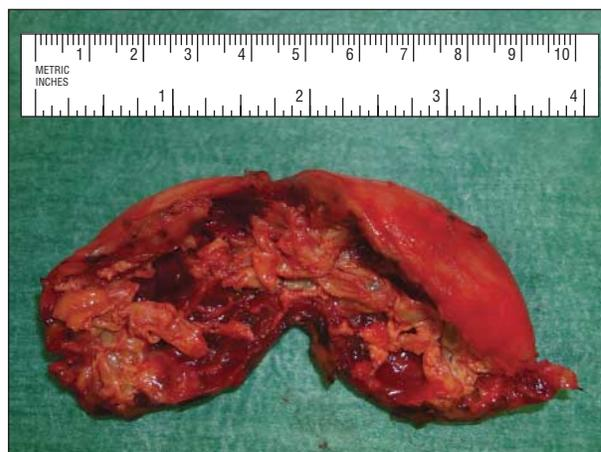

Figure 2. After it was opened, the cyst was seen to contain a reactive capsule, multiple septa, and yellowish pulp.